



# Rishi Vansh

All India Institute of  
Medical Science Rishikesh

**AIIMS**  
Department of Pediatrics  
Genetic -

**Volume 5**  
**Issue 10, Oct 2024**

H4

H3

H2A

H2B

H1



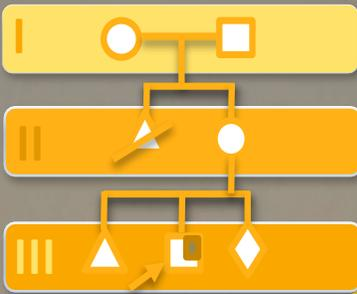

### From the desk of Editor

The genetic division of the Pediatric Department publishes a monthly newsletter for all Medical Professionals. The newsletter is related to genealogical parlance and is a deliberate attempt to enhance awareness of genetic disorders with recent updates.

## Editorial Board

**Chief Patron**  
Prof. Meenu Singh  
(Executive Director)  
**Patron**  
Prof. Jaya Chaturvedi  
(Dean academic)  
**President**  
Prof. N. K. Bhat  
(HOD)

**Editor**  
Dr. Prashant Kumar Verma  
**Asso. Editor**  
Dr. Manisha Naithani  
**Assi. Editors**  
Dr. Vinod Kumar  
Dr. Pooja Bhadoria

Author: Prashant Kumar Verma<sup>1</sup>,  
<sup>1</sup> Department of Pediatrics, Chairperson of Medical Genetic division,  
AIIMS Rishikesh, Uttarakhand, India  
DOI: 10.13140/RG.2.2.10209.11363

Reviewer: Dr. Raksha Ranjan,  
<sup>1</sup> Department of Pediatrics, AIIMS Bathinda, Punjab, India

## Progeroid Syndromes Like (PSL)-IV / LAMIN A/C related disorders/ Malouf syndrome / Najjar syndrome (Cardiogenital Syndrome)



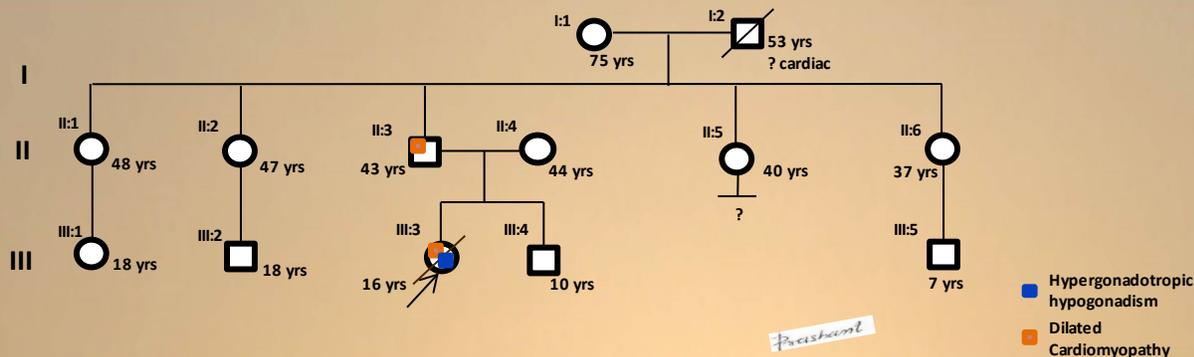

## Collagenoma



- Collagenoma Definition: A hamartomatous\* collection of normal collagen fibers with variable elastic fibers. Collagenomas are classified according to number (single or multiple), position, and somatic or germline variation in the genome.

\*A hamartoma is mostly a benign mass of disorganized tissue native to a particular anatomical location. While the presence of the normal tissue at an abnormal anatomical location is called heterotopic.

### Insight:

1. What is the solitary collagenoma?
2. What is the phenotype spectrum of the Cardiogenital syndrome?
3. Does "Case III: 4" have any possibility for evolving the pathological phenotype of his sibling?
4. What is the possible differential diagnosis in a case with predominantly involvement of cardiac and gonadal tissue?
5. How would you predict the changes in protein structure for a novel single-point variant?

## Plausible tenets:

Monogenic disorders having Hypogonadism PLUS Cardiac involvement as presenting features:

MIM Number	Phenotype (Syndrome)	Gene/MOI	Miscellaneous /Pointers
#212112	Cardiomyopathy, Dilated, With Hypogonadotropic Hypogonadism	LMNA/AD	Mild progeria features present
#602390	Hemochromatosis, Type 2A; HFE2A	HJV/ AR	Increase Iron levels
#212720	Martolf Syndrome 1; MARTS1	RAB3GAP2/ AR	Severe MR, nail dysplasia
#176670	Hutchinson-Gilford Progeria Syndrome; HGPS	LMNA/AD	Classical progeria syndrome
#235200	Hemochromatosis, Type 1; HFE1	HFE/ AR	Increase Iron levels
#614921	Congenital Disorder Of Glycosylation, Type It; CDG1T	PGM1/ AR	Highly variable phenotype , exercise intolerance, hypoglycemia, episodic
#619422	Spinocerebellar Ataxia, Autosomal Recessive 31; SCAR31	ATG7/AR	Ataxia
#203800	Alstrom Syndrome; ALMS	ALMS1/AR	Eye-renal involvement
#616541	Short Stature, Microcephaly, And Endocrine Dysfunction; SSMED	XRCC4/ AR	Hypotelorism, acanthosis nigricans, severe attention deficit
#608540	Congenital Disorder Of Glycosylation, Type IK; CDG1K	ALG1/AR	Nephrotic syndrome, contractures
#212065	Congenital Disorder Of Glycosylation, Type IA; CDG1A	PMM2/AR	Abnormal isoelectric focusing of serum transferrin (type 1 pattern)
#258450	Progressive External Ophthalmoplegia With Mitochondrial DNA Deletions, Autosomal Recessive 1; PEOB1	POLG/ AR	Severe mitochondrial myopathy
#613313	Hemochromatosis, Type 2B; HFE2B	HAMP/AR	Increase Iron levels
#160900	Myotonic Dystrophy 1; DM1	DMPK/ AD	Myotonia, progressive disorder, cataract
#615084	Mitochondrial DNA Depletion Syndrome 11; MTDPS11	MGME1/AR	Emaciation, profound growth failure, exercise intolerance
#607426	Coenzyme Q10 Deficiency, Primary, 1; COQ10D1	COQ2/AR	Muscle weakness, progressive, Exertional fatigue, lipid accumulation
#182900	Spherocytosis, Type 1; SPH1 with deletions (p21p11.1)	ANK1/AD	Hyperbilirubinemia, increased osmotic fragility
#163950	Noonan Syndrome 1; NS1	PTPN11/ AD	Downslanting palpebral fissures Ectodermal changes
#615981	Bardet-Biedl Syndrome 2; BBS2	BBS2/ AR	Polydactyly, Retinitis pigmentosa obesity
#602668	Myotonic Dystrophy 2; DM2	ZNF9/ AD	Myotonia, proximal muscle weakness, Cataracts, posterior, subcapsular, iridescent
#253250	Mulibrey Nanism; MUL	TRIM37/ AR	Pericardial constriction
#146255	Hypoparathyroidism, sensorineural deafness, and renal dysplasia syndrome; HDRS	GATA3/ AD	Hypoparathyroidism, sensorineural deafness
#609286	Progressive External Ophthalmoplegia With Mitochondrial DNA Deletions, Autosomal Dominant 3; PEOA3	TWNK/AD	Late onset, muscular weakness, psychomotor retardation
#309801	Linear Skin Defects With Multiple Congenital Anomalies 1; LSDMCA1	HCCS/XLD	Microphthalmia, microcephaly, short stature
#230740	GAPO Syndrome; GAPOS	ANTXR1/ AR	Skeletal dysplasia, ectodermal changes
#604250	Hemochromatosis, Type 3; HFE3	TFR2/ AR	Increased iron levels
#222300	Wolfram Syndrome 1; WFS1	WFS1/ AR	Sensorineural hearing loss with optic atrophy
#277700	Werner Syndrome; WRN	RECQL2/ AR	Atypical progeroid features

**Possibilities for age dependent penetration of sibling phenotype in Case III: 4-** Pedigree analysis shows vertical transmission and, there is 50% possibility for carrying the pathological variant. However, prediction of exact phenotype without molecular testing is not possible, additionally somatic and germ-line mosaicism have been also reported with LMNA gene.

## Thought Riveting:

- 🔊 What is the specific LMNA protein domain change associated with Malouf syndrome?
- 🔊 What are the evolutionary changes in LMNA protein of the longest-living animals?
- 🔊 How does the LMNA protein interact with SMC complex gene expression in cardiomyocytes?
- 🔊 Would you like to recommend cardiac ECHO for an apparently asymptomatic sporadic case of hypogonadism?

## Predicting the changes of protein structure for a novel single-point variant:

1. Get the wild protein structure in PDBfile format by
2. AlphaFold Protein Structure Database <https://alphafold.ebi.ac.uk/entry/>

**Prelamin-A/C**  
AF-P02545-F1-v4

Download [PDB file](#) [UniProt file](#) [Predicted aligned view](#)

Share your feedback on structure with Google DeepMind [Looking great](#) [Could be improved](#)

Information

Protein: Prelamin-A/C  
Gene: LMNA  
Source organism: Homo sapiens (Human) go to search of  
Uniprot: P02545 go to UniProt of  
Experimental structures: 25 structures in PDB for P02545 go to PDB for  
Biological function: Prelamin-A/C can accelerate smooth muscle cell senescence (PM26627485) go to search muscle cells (PM61), leading to arterial failure, genome instability, and pro-

3. Get the PDB file; Download it, and upload it in **DynaMut** software with mutation submission <https://biosig.lab.uq.edu.au/dynamut/prediction>

4. DynaMut analysis and prediction of protein stability changes upon mutation using Normal Mode Analysis

**DynaMut - Run Prediction**

Single Mutation

Provide a wild-type structure\*  
Select a structure from Uniprot or PDB  
Uniprot ID:  PDB ID:

Provide a wild-type structure\*  
Select a structure from Uniprot or PDB  
Uniprot ID:  PDB ID:

Mutation details  
Mutation:  Residue:

Run Prediction

## Classical cardiac manifestation of LMNA with HGPS

- Advanced atherosclerosis, which leads to heart failure with or without cardiac infarction (a median age of 13).
- Degenerative changes in smooth muscles and basement membrane (arterial smooth muscle dystrophy) are the peculiar findings in vessels besides atherosclerotic plug.
- Unexplainable significant reduction of type I collagen in basement membranes, adventitia, and media.